

Pointed Tooth

Patient

- 16 year old female

Diagnosis

- Dental malalignment
- Narrow dental arches
- Class II skeletal relations
- Mild bi-maxillary dental protrusion

Treatment

- Non-extraction alignment
- Mild arch wire dental arch expansion
- Elastics for vertical and anterior-posterior correction

Brackets

- Number repositioned 0

Appointments

- Total 8
- Detail wire bends 1

Expected treatment time

- 18 months

Actual treatment time

- 16 months



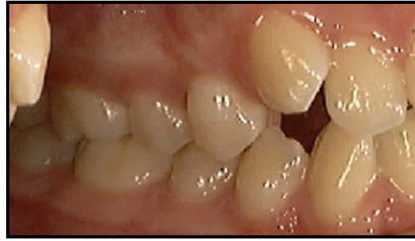

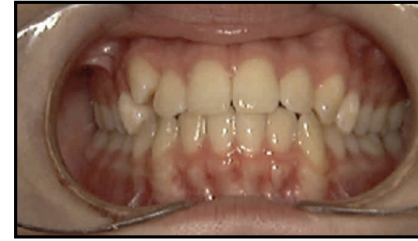

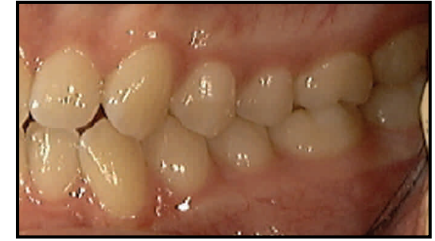

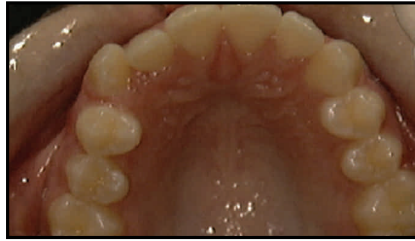

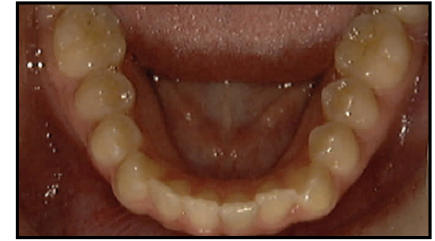

Pre-treatment
Images

OrthoCAD



IT'S ABOUT TIME



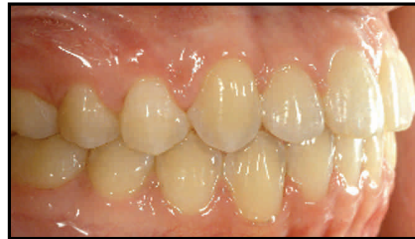

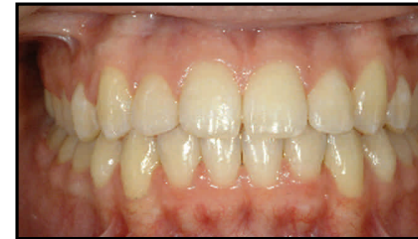

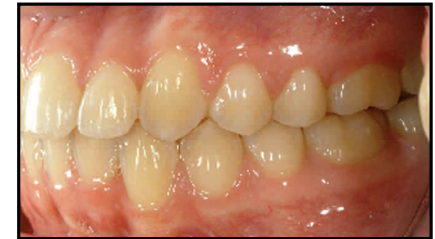

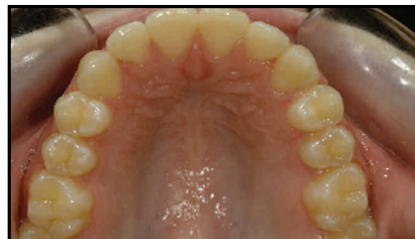

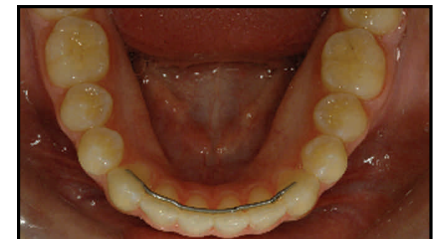

Post-treatment
Images

Courtesy of Michael Mayhew, DDS, MS